

Central Lancashire Online Knowledge (CLOK)

Title	Does immediate loading of a single implant in the healed anterior maxillary ridge improve the aesthetic outcome compared to conventional loading.
Type	Article
URL	https://clock.uclan.ac.uk/id/eprint/38665/
DOI	https://doi.org/10.1038/s41405-021-00083-4
Date	2021
Citation	Baireddy, Radhika J, Cook, Neil, Li, Siwei and Barrak, Fadi N (2021) Does immediate loading of a single implant in the healed anterior maxillary ridge improve the aesthetic outcome compared to conventional loading. BDJ Open.
Creators	Baireddy, Radhika J, Cook, Neil, Li, Siwei and Barrak, Fadi N

It is advisable to refer to the publisher's version if you intend to cite from the work.
<https://doi.org/10.1038/s41405-021-00083-4>

For information about Research at UCLan please go to <http://www.uclan.ac.uk/research/>

All outputs in CLOK are protected by Intellectual Property Rights law, including Copyright law. Copyright, IPR and Moral Rights for the works on this site are retained by the individual authors and/or other copyright owners. Terms and conditions for use of this material are defined in the <http://clock.uclan.ac.uk/policies/>

ARTICLE OPEN



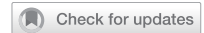

Does immediate loading of a single implant in the healed anterior maxillary ridge improve the aesthetic outcome compared to conventional loading?

Radhika J Baireddy¹, Neil Cook¹, Siwei Li² and Fadi Barrak²

© The Author(s) 2021

BACKGROUND: Immediate loading is an attractive option for avoiding secondary surgery. However, it is unclear whether it provides a better aesthetic outcome compared to conventional loading with implants placed in healed ridges.

AIMS: To compare the aesthetic outcomes of immediately and conventionally loaded single implants in healed anterior maxillary ridges.

METHODOLOGY: A systematic review using PICO was conducted. EMBASE, MEDLINE and DoSS databases were searched. The Cochrane Risk of Bias tool for Randomised Controlled Trials and the Effective Public Health Practice Project tool for other study designs were used for quality appraisal. A narrative synthesis was undertaken.

RESULTS: A total of 622 articles were identified. After screening, a total of five papers were included. Results indicated no statistically significant difference in pink or white aesthetic scores between the immediate and conventional loading groups at 1- and 5-year review and the Papilla Index at the 1-year review.

CONCLUSION: Within the limitations of this review, immediate loading of single implants provides a comparable aesthetic outcome to conventional loading in healed ridges of the anterior maxillary.

BDJ Open (2021)7:30; <https://doi.org/10.1038/s41405-021-00083-4>

INTRODUCTION

Missing single anterior teeth constitute >50% of referrals made to implant clinics.¹ Patients undergoing implant surgery have a strong desire to immediately restore function and aesthetics after implant placement with a restoration that resembles the adjacent teeth.^{2–4} Implants, when restored immediately after implant placement, can fulfil these desires.² Immediate loading is when the restoration is placed at the time of surgery or within one week, thus bringing the implant into function.^{5,6} The immediate loading protocol is attractive to patients and clinicians due to potentially reduced treatment time, avoidance of second-stage surgery and the need to wear a removable provisional denture (RPD), thus bringing immediate comfort.^{2,3,7} Conventional loading is recommended for patients who require significant bone augmentation, have poor primary stability or are medically compromised.^{8,9} A systematic review of patients' perspectives of implants placed immediately after extraction has demonstrated a 93% satisfaction rate pertaining to aesthetics for immediate loading and 91% for conventional loading.¹⁰

However, immediate implant placement may not be possible in some situations, such as where there is a large periapical lesion requiring significant bone healing or where there is a delayed presentation of the patient. In these circumstances, the implant is placed in healed ridges, two or more months following the removal of the tooth as opposed to immediately

after extraction. To the authors' best knowledge, there has not been a review of the aesthetic outcomes of immediate and conventional loading of implants placed in healed ridges.

This is relevant as conventional loading of implants placed in healed ridges requires a temporary prosthesis to replace the missing tooth during the healing period. A survey of patient priorities in implant treatment found that 30% of patients ranked avoidance of RPD after implant treatment as the top priority.¹¹

A Cochrane review comparing immediate and conventional loading in implants placed in healed sites concluded no clinically significant difference in implant and prosthetic failure between the two groups.⁶ Other systematic reviews demonstrated comparable survival rates.^{7,12} The success and survival rates are comparable between immediate and conventional loading of implants placed in healed sites.¹³ The aim of this review is to compare the aesthetic outcome of immediate and conventional loaded single implants in healed ridges.

Clinical considerations for implant placement at different healing stages after extraction are unique and divergent.⁷ The healing of the socket is predictable up to 6–8 weeks; following that, bone healing occurs at a variable rate.¹⁴ Therefore, it will be beneficial if a comparison between immediate and conventional loading for healed sites in the maxillary aesthetic zone is made separately.¹¹ The existing evidence comparing the aesthetic

¹School of Dentistry, University of Central Lancashire, Preston, England. ²Visiting Specialist Services Academy Ltd, London, England. email: FNBarrak@uclan.ac.uk

Received: 6 April 2021 Revised: 2 July 2021 Accepted: 13 July 2021

Published online: 12 August 2021

outcomes of immediate and conventional loading of dental implants is from implants placed at varied time points after extractions, which can introduce variables due to different healing stages.^{6,12,15,16} Two systematic reviews (Cheng et al.¹² and Benic et al.¹⁵) have looked at implants placed in healed sites separately, comparing aesthetic outcomes between immediate and conventional loading. However, reported outcomes were from one Randomised Controlled Trial (RCT) only.² Cheng et al.¹² selectively reported on only one aesthetic outcome whereas the original RCT² reported on three aesthetic outcomes. There have since been more RCT's published on this topic.

Aesthetic outcomes of a single implant depend on the peri-implant hard and soft tissue.¹² Pink Esthetic Index (PES), which assesses the peri-implant soft tissue;¹⁷ White Esthetic Index (WES), which is an aesthetic scoring of the implant crown;¹⁸ and Papilla Fill Index (PFI)/Papilla Index (PI)¹⁹, which assesses the size of the gingival papilla, are widely reported aesthetic indices in implant dentistry.⁸

Patients are more likely to be concerned about immediate loading in the upper aesthetic zone than the lower.¹ The aesthetic outcome is dependent on the soft tissues and bone contour around the implant^{17,18} (the difference in the width of keratinised tissue around upper and lower teeth²⁰ can cause different PES and WES scores between the two regions). Therefore, this study aimed to compare the aesthetic outcome of the immediately and conventionally loaded single implants in healed ridges in the anterior maxilla.

REVIEW QUESTION

PICO was used to frame the review question. Patient: adults undergoing rehabilitation of single edentulous space in the healed anterior maxillary ridge with implant-supported restoration; Intervention: Immediate implant-supported fixed provisional restoration; Comparator: Delayed implant-supported fixed provisional restoration and Outcome: Aesthetics outcome (including PES, WES and PI score).

Based on the existing literature, a hypothesis might be formulated that immediate loading of a single implant in the healed anterior maxillary ridge improves the aesthetic outcome when compared to conventional loading.

METHODS

Design

Following the initial scoping searches and formulation of the research question, Dentistry and Oral Sciences Source (DOSS) and MEDLINE were searched using the EBSCOhost platform on 22/02/2020. EMBASE was searched using the Ovid interface on 27/02/2020. Table 1 presents the search strategy for MEDLINE. Search strategy for EMBASE and DOSS databases are presented in Supplementary Tables 1 and 2. The searches were supplemented with hand searching of the references in the existing systematic reviews.^{6,7,12,15,16} A PRISMA (Preferred Reporting Items for Systematic Reviews and Meta-Analyses)²¹ workflow was used.

Inclusion criteria

- Adults (minimum 18 years old with no upper limit)
- Single implant-supported restoration in the maxillary aesthetic zone (UR5 to UL5)
- Partially edentulous patients
- Provision of implant-supported fixed provisional restoration
- Implants placed in healed sites
- Aesthetic outcome measured
- English language
- Randomised controlled trials
- Prospective cohort studies
- Quantitative studies.

Exclusion criteria

- Case series/case studies
- Edentulous patients
- Implant-supported multi-unit bridge in the anterior region
- Removable provisional or direct, definitive restorations
- Studies with no aesthetic outcomes
- Implants placed in the mandible anterior region¹⁶
- Combined data from Type 1, Type 2, Type 3 and Type 4 placements
- Studies reporting separate bone augmentation procedure
- Combined data from mandibular and maxillary implants.

Data extraction

Study characteristics including study design, participant characteristics, inclusion criteria, exclusion criteria, method of randomisation, type and timing of implant placed, site of implants, surgical procedure, soft tissue conditioning with a temporary crown, the timing of definitive crown in immediate loading group, the timing of definitive crown in delayed loading group, aesthetic outcome measures and loss to follow-up/excluded were extracted. The full data extraction table is presented in Supplementary Table 3. The mean PES, mean WES and percentage of implants with complete papilla at all available review time points were extracted for the immediate and delayed loading groups.

Analysis/synthesis

Cochrane Risk of Bias Tool for Randomised Controlled Studies was used to appraise Randomised Control Trials.²² Effective Public Health Practice Project (EPHPP) Quality assessment tool for quantitative studies²² was used to appraise cohort studies. A descriptive synthesis was undertaken due to the heterogeneity of the included studies. Subgroup narrative analysis was undertaken based on the scoring systems (PES, WES and PI).

RESULTS

A total of 623 studies were identified. Fifteen were duplicates, so abstracts and titles of 608 papers were assessed. Five hundred and ninety studies were excluded at this stage. Full-text articles of 18 studies were obtained and analysed for inclusion in the review. Based on the exclusion criteria, six RCT's were excluded as the implants were directly loaded with definitive restoration rather than provisional restorations.^{23–28} Two studies had from both maxillary and mandibular teeth.^{29,30} Two studies did not report the aesthetic outcome.^{31,32} Two studies looked at early implant placement.^{18,33} One was a case report.³⁴ A table of excluded studies with detailed reasoning and references is presented in Supplementary Table 4.

Following the PRISMA²¹ workflow chart (Fig. 1), five studies were included in this review after assessing the inclusion and exclusion criteria.^{2,35–38}

Study characteristics are presented in Table 2. Three studies were RCTs, and two were prospective cohort studies. The sample size varied between 23 and 94. Mean age was similar across all studies, being around 40 years. Single implants were placed in the maxilla from the upper right second premolar to left second premolar in healed ridges. All the implants were restored with a temporary crown (immediate or delayed) followed by a definitive crown. All the studies assessed aesthetic outcomes. The summary of the findings is shown in Table 3. Tables 4 and 5 illustrate the risk of bias.

Pink esthetic score (PES)

All the RCT's that compared immediate loading with conventional loading identified no clinically significant statistical difference in the PES at 1 year (den Hartog et al.², Gjølvd et al.³⁵) and at 5 years (den Hartog et al.³). Cohort studies reported comparable PES for the immediately loaded implants to the contralateral tooth (Heydecke et al.³⁷ Raes et al.³⁸). All studies except one study (Hall et al.³⁶) reported PES as an aesthetic outcome.

Table 1. Search strategy for MEDLINE (HOST: EBSCO).

Immediate implant-supported fixed provisional restoration.	Immediate (temporary or provisional or interim) N5 (crown or restoration or prosthesis) (MH "dental prosthesis, implant-supported") (MH "dental restoration, temporary") Immediate loading
Aesthetic scores	"Pink? esthetic score*" PES "Modified pink? esthetic score" "Mod*PES" "White? esthetic score*" WES "Papilla index N3 score*" "?esthetic* N2 outcome"
Delayed implant-supported fixed provisional restoration.	Delayed (temporary or provisional or interim) N5 (crown or restoration or prosthesis) (MH "dental prosthesis, implant-supported") (MH "dental restoration, temporary") Delayed loading
Single implant	Implants* "single N3 implant" "endosseous implant*" (MH "dental implants") (MH "dental implants, single-tooth")
#	Query
S24	S5 AND S12 AND S17 AND S23
S23	S18 OR S19 OR S20 OR S21 OR S22
S22	(MH "dental implants, single-tooth")
S21	(MH "dental implants")
S20	TX "endosseous implant"
S19	TX "single N3 implant"
S18	TX implants*
S17	S13 OR S14 OR S15 OR S16
S16	TX delayed loading
S15	(MH "dental restoration, temporary")
S14	(MH "dental prosthesis, implant-supported")
S13	TX Delayed (temporary or provisional or interim) N5 (crown or restoration or prosthesis)
S12	S6 OR S7 OR S8 OR S9 OR S10 OR S11
S11	TX WES
S10	TX "White? esthetic score"
S9	TX "Mod*PES"
S8	TX "Modified pink? esthetic score"
S7	TX PES
S6	TX "Pink? esthetic score"
S5	S1 OR S2 OR S3 OR S4
S4	Immediate loading
S3	(MH "dental restoration, temporary")
S2	(MH "dental prosthesis, implant-supported")
S1	TX immediate (temporary or provisional or interim) N5 (crown or restoration or prosthesis)

Asterisk (*) and question mark (?) were used as wildcards to maximise search results. An asterisk (*) was used to specify any number of characters at the end of a root word. A question mark (?) was used to represent a single character, anywhere in the word when there are variable spellings for a word.

A statistically significant improvement in PES from the baseline score (definitive crown fit stage) to the 1-year review was noted in both the groups (den Hartog et al.², Gjølvdal et al.³⁵). Heydecke et al.³⁷ and Raes et al.³⁸ reported an improvement from baseline in the immediately loaded cohort at 1-year review, and PES stabilised for the next two years; these studies did not report conventional loading. Den Hartog et al.² reported an improvement in the mean PES from 1-year review to 5-year review in both groups.

Raes et al.³⁸ reported no statistical difference in the PES between the 1-year review and 8-year review for the immediately loaded cohort; the study did not report outcome for the conventional loading cohort. Raes et al.³⁸ and Gjølvdal et al.³⁵ used the original indexing method (PES) by Furhauser et al. Den Hartog et al.² used the modified version of PES by Belser et al.¹⁸ Heydecke et al.³⁷ failed to mention the type of PES indexing used.

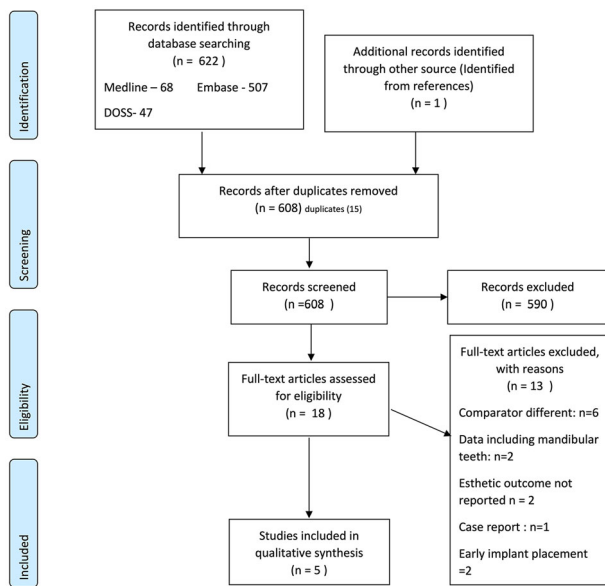

Fig. 1 PRISMA fowchart for selecting eligible studies. A total of 5 studies were enrolled in this systematic review.

White esthetic score (WES)

Only three studies reported WES as an outcome measure (den Hartog et al.², Gjølvd et al.³⁵, Raes et al.³⁸). The RCT's comparing immediate and conventional loading reported no statistically significant difference for WES between the groups at the 1 year (den Hartog et al.², Gjølvd et al.³⁵) and at 5 years (den Hartog et al.²) review appointments. Raes et al.³⁸ reported 40% of the immediately loaded implants showed almost perfect WES score, 40% showed acceptable WES and 20% unfavourable WES scores at the 1-year review. Raes et al.³⁸ did not report 8-year review data for WES, and the study did not report conventional loading.

Raes et al.³⁹ reported a high percentage (20%) of aesthetic failures WES ≤ 5; the mismatch of the colour of the crown was the most common reason for this failure.

Papilla index (PI)

All the RCT's considered PI as an aesthetic outcome and reported no statistically significant difference between immediate and conventional loading at 1-year review appointment (den Hartog et al.², Gjølvd et al.³⁵, Hall et al.³⁶). The statistical data for comparison between the immediate and conventional group at 5 years review is not available (den Hartog et al.²). The cohort study reporting PI scores for the immediately loaded group reported 90.6% of the implants had complete papilla fill at 1 year (Heydecke et al.³⁷). Raes et al.³⁹ did not consider PI as an aesthetic outcome.

Papillary Index had the most heterogeneous data reported. An RCT conducted by Hall et al.³⁶ used a modified papilla index scoring. The study did not report individual scoring for the immediate and conventional group, and it reported combined papilla indices either remained unchanged (28%) or improved (63%) at 1- year review. Den Hartog et al.² reported that 43.3% of implants had a complete papillary fill in the immediate group compared to 33.9% in the conventional group at the 1-year review. At 5 years, the percentage was further reduced to 36.5% (immediate) and 25.9% (conventional). On the contrary, the multicentred cohort study reported high scores of 90.6% at 1 year, 92.8% at 2 years and 88.6% at 3 years (Heydecke et al.³⁷).

The included studies were of low-medium risk of bias in the sequence generation and allocation concealment.^{2,35–38} Only den Hartog et al.² and Raes et al.³⁸ blinded the outcome assessor. The studies have low to high risk for incomplete outcome reporting,

and selective reporting.^{2,35–38} Risk of bias tables are presented in Tables 4 and 5. The studies had limitations. The study by Heydecke et al.³⁷ did not mention the scoring system used for PES. Two types of indexing methods with different scoring criteria are described in the literature for PES.^{17,18} The studies by Gjølvd et al.³⁵ and Raes et al.³⁸ used PES scoring system by Furhauser et al.¹⁷ while den Hartog et al.² used the PES scoring system by Belser et al.¹⁸ PES scoring system described by Furhauser et al.¹⁷ assesses the peri-implant soft tissue at seven variables; each variable is scored between 0 and 2 with a maximum score of 12. Belser et al.¹⁸ assesses the peri-implant soft tissue at 5 variables; each variable is scored between 0 and 2 with a maximum score of 10. Gjølvd et al.³⁵ and Hall et al.³⁶ reported only 1-year review data. Hall et al.³⁶ presented combined data of both immediate and conventional loaded groups making it difficult to compare data. Raes et al.³⁸ selectively reported data; only PES was reported in the 8 years review paper. 1-year results of the same prospective cohort study were published in another paper, and it reports both PES and WES data.³⁹ No statistically significant difference was found between 1 year and 8 years follow up for PES ($p \geq 0.470$). The clinical protocol followed across the studies also varied considerably, and due to the heterogeneous nature of the data, a meta-analysis was not possible.

DISCUSSION

The aim of this review was to compare the aesthetic outcome of immediate and conventional loaded single implants in healed ridges. The hypothesis that immediate loading of a single implant in the healed anterior maxillary ridge improves the aesthetic outcome when compared to conventional loading was rejected. As a body of evidence, when PES, WES and PI were all considered, the included studies in this review suggest that immediate loading of single implants placed in healed sites of the maxillary aesthetic zone provides comparable aesthetics to conventional loading of implants in the short term (up to 5 years).

The finding is in contrast to some suggestions that immediately loaded implants provide better aesthetics as the healing of the soft tissues occurs against the natural shape of the provisional restoration.³ One possibility could be that the implants were placed in healed sites.¹³ Chappuis et al.³⁹ described the dimensional changes in the facial bone after extraction. The extent of resorption affects the soft tissue anatomy at the implant site.⁴⁰ The amount and appearance of the soft tissue before implant placement might be more relevant for aesthetics than the timing of loading.²

Primary stability is an essential factor before considering the immediate loading of an implant.¹⁴ Conventional loading should be considered if primary stability is not achieved or in the presence of poor prognostic factors.³ The authors of this review acknowledge that in addition to the timing of loading, the aesthetic outcome of a single implant-retained restoration is dependent on multiple factors. The surgical skill of the surgeon is a confounding factor for achieving a high standard aesthetic outcome.⁴¹ The study by Heydecke et al.³⁷ was carried out at multiple centres by surgeons with a varied skill set; this is considered as a limitation by the study. Hall et al.³⁶ had both experienced and trainee surgeons who performed the implant surgery. However, it does not report the individual's scores for each surgeon. These could lead to heterogeneity due to different levels of surgical skills of the operators. According to Busser et al.⁴¹, aesthetic failures can be minimised by proper patient selection and training of the surgeon. An ideal 3-dimensional prosthetic driven implant position is essential to achieve good soft tissue stability and aesthetics.³ Clinicians should ensure ≥1.5 mm of buccal bone to maintain aesthetics over the long term.⁴² Raes et al.³⁸ noticed a reduction of buccal bone after eight years of implant placement in the immediately loaded cohort; however,

Table 2. Study characteristics.

	Gjelvold et al. 2017	Den Hartog et al. 2016	Heydecke et al. 2019	Hall et al. 2007	Raes et al. 2018
Study design	RCT - parallel groups	RCT - parallel groups	Prospective cohort study	RCT - parallel groups	Prospective cohort study
Number of participants	50	62	94	28	23
Setting	Centre of Dental specialist care, Malmo	Oral and Maxillofacial surgery of the university medical centre, Groningen	Eight participating centres (Austria, Germany, Italy, Serbia and The USA)	Oral Implantology Area of research strength, University of Otago, New Zealand.	University Hospital, Ghent
Participant allocation	Parallel design 25—Immediate load 25—Delayed load	Parallel design 31—Immediate load 31—Delayed load	Prospective single cohort 99 implants- placed in 94 patients (5 patients received 2 implants each)	Parallel design 14—Conventional restoration group 14—Immediate restoration group	Prospective cohort IIT—Immediate Implant treatment—16 CIT—Conventional implant treatment—23
Participants age Mean $\pm$ years (range)	Immediate group Mean age 40.8 ± 13.3 (19.0–66.6) Delayed group Mean age 40.9 ± 15.5 (18.5–76.7)	Immediate load Mean age 38.4 ± 14.0 (18–66) Delayed load Mean age 40.1 ± 14.4 (18–67)	Mean age 41.1 ± 14.3 years (range 18–79 years)	Mean age 43.3 years (range 21–71 years) The paper mentions “No statistical difference between both groups for age”	IIT—mean age 45; age range 22–68 CIT—mean age 40; age range 19–75
Participants sex	Immediate group 14 Men/11 Women Delayed group 6 Men/19 women	Not mentioned	57.4% female and 42.6% male	The paper mentions “No statistical difference between both groups for gender”	IIT—10 men, 6 women CIT—12 men, 11 women
Site of implants	Incisor, Canine or premolar in Maxilla Paper does not mention the number for each site	Central incisor- 14 Lateral incisor- 10 Canine- 4 First Premolar- 3	Central incisor- 9 Lateral incisor- 17 Canine- 7 First Premolar- 33 Second premolar- 33.	Incisor, Canine, first premolar or second premolar in Maxilla Paper does not mention the number for each site	Central incisor- 3 IIT, 3 CIT Lateral incisor- 5IIT, 10 CIT Canine- 2 IIT, 1 CIT First premolar- 6 IIT, 9 CIT
Bone condition	Healed bone (4 or more months after extraction)	Healed bone (3 or more months after extraction)	Healed bone (≥ 2 months after extraction)	Healed bone	Healed bone (>3 months after extraction)
Type of implant placed	Tapered internal implants (BioHorizons)	Nobel replace tapered groovy implant (Nobel Biocare)	Nobel Biocare	Southern implants- tapered implants (2.5–4 mm) Roughened surface Sa of 1.43 μm	Astra tech implant system, Osseospeed.
Intervention: type and timing of immediate temporary crown	Screw retained – Titanium temporary abutment with a composite crown <i>Immediate</i>	Screw retained temporary crown. <i>Within 24 h of implant placement</i>	A cement- or screw-retained provisional 86 implants- temporary abutment with temporary crown were placed immediately. 13- final abutments with temporary crowns were placed immediately. <i>Within 24 h following surgery</i>	Screw retained provisional crown. <i>Within 4 h of Implant surgery</i>	Titanium direct abutment and acrylic crown Cement retained provisional crown with temporary cement (temp bond) <i>Immediate</i>
Occlusion of the immediate temporary crown	Light centric contact relation and free from eccentric contacts with opposing teeth	Crown was free from centric contacts with opposing teeth	Functionally loading	Free of contacts in maximum intercuspation and excursions	Clear of all contacts in centric occlusion and eccentric movements.
Comparator: type and timing of delayed temporary crown	Screw Retained – Titanium temporary abutment with a composite crown <i>4 months</i>	Screw retained temporary crown. <i>3 months of healing</i>	Not applicable	Screw retained provisional crown. <i>26 weeks of healing</i>	Not applicable

Table 2 continued

	Gjelvold et al. 2017	Den Hartog et al. 2016	Heydecke et al. 2019	Hall et al. 2007	Raes et al. 2018
Timing of definitive crown in immediate loading group	2 months from implant installation	6 months from implant installation	Within 6 months after implant placement	8 weeks pf provisionalization	10 weeks following implant surgery
Timing of definitive crown in delayed loading group	After 8 months of implant placement	6 months from implant installation	Not applicable	8 weeks pf provisionalization	Not applicable
Definitive crown	Customised Zirconia abutment with titanium base, cemented or screw retained	Customised Zirconia abutment cemented, or screw retained	Cement or screw retained NobelProcera crown with a titanium or zirconia abutment	Screw retained metal ceramic crown on hexed old cylinders	Titanium abutment and full ceramic crown Cement retained crown
Outcome assessed.	Primary (PES, WES and Papilla Index)	Secondary (PES, WES, and Papilla Index)	Secondary outcome (Papilla Index and PES)	Primary (Papilla Index)	Primary (PES and WES)

the PES index remained stable/comparable to conventional loading.

Flap design and soft tissue augmentation are other confounding factors for aesthetics. Esposito et al.⁴³ suggested there is no significant difference between types of flap designs for aesthetics and that sites receiving soft tissue grafting achieved better aesthetics. Lin et al.²⁰ showed that lack of sufficient keratinised tissue around an implant is associated with tissue inflammation, mucosal recession and attachment loss, which in turn affects the aesthetics. Amongst all immediately loaded cohorts, authors observed Heydecke et al.³⁷ reported a higher percentage of implants with complete PI scores compared to the other studies included in this review. It is not clear if this can be attributed to different flap designs or soft tissue augmentation used in the study by Heydecke et al.³⁷ Another factor is guided bone regeneration. A recent study on beagle dogs has found a minimum thickness of 1.5 mm of buccal bone is required to prevent physiological and pathologic bone loss.⁴² Four of the studies in this review have performed guided bone regeneration during the implant placement surgery to improve the thickness of the buccal bone^{2,35–38} for both immediate and conventional loading. Guided bone regeneration might contribute to a good aesthetic outcome reported for both immediate and conventionally loaded implants. Soft tissue conditioning and emergence profile using the provisional restoration is another factor contributing to aesthetics. The provisional crown is used to shape the soft tissues around the implants so that the final restoration has an ideal emergence profile.^{44,45} The evidence is sparse on this topic.⁴⁶ Only one study by Gjelvold et al.³⁵ carried out soft tissue conditioning using provisional crown for the conventional group. As the studies reported in this review are heterogeneous, the effect of confounding factors on the aesthetic outcomes should be considered. Despite the heterogeneity of confounding factors found in the studies reported in this review, the findings from the PES, WES or PI indices suggest immediate loading provide comparable aesthetic outcomes to conventional loading.

Strengths and limitations of the review

Unlike previous reviews in this area which have included mixed data maxillary, mandibular teeth^{6,12,15,16} and all types of placement protocols, this review presents results related to a specific clinical situation (implants placed in healed ridges of the aesthetic zone of the maxilla). The previous systematic reviews^{12,15} on this topic have drawn conclusions based on only one RCT, whereas this systematic review has collected data from three RCT's and two prospective cohort studies looking at the same clinical situation. A dental specific database, DOSS, was also used to identify papers.

The review only included papers in the English language; this could be a limitation as important information published in other languages could be missed. The review looked at implants placed in healed sites only, so the results would not apply to immediate (Type 1) and early (Type 2) placement protocols. The overall quality of evidence for each outcome is moderate based on critical analysis. The evidence included three RCT's and two prospective cohort studies. All studies included in this review had a similar design, in which implant placement was followed by either immediate or conventional provisional restoration and then definitive restoration. Based on the findings in this review, the authors propose that future RCTs with strict inclusion criteria of the specific clinical situation with a large number of participants and long-term results will likely provide significant evidence on the aesthetic outcomes. A systematic review of aesthetic outcomes along with an outcome based on patient opinion (e.g. questionnaires) can potentially provide further insights. The reviewer would be able to compare PES, WES and PI indices with patients satisfaction, thus strengthening the decision-making process for the clinicians.

Table 3. Summary of findings.

Outcome	Gjelvold et al. 2017 participants: 50 Immediate Delayed	Den Hartog et al. 2016 participants: 62 Immediate Delayed	Heydecke et al. 2019 participants: 94 Immediate Delayed	Hall et al. 2007 participants: 28 Immediate Delayed	Raes et al. 2018 participants: 23 Immediate	Overall quality
PESAt 1 year Mean $\pm$ SD (Range)	10.36 $\pm$ 2.46 (Range 3–14)	7.1 $\pm$ 1.5 (Range 3–10)	6.5 $\pm$ 1.6 (Range 4–9)	Not an outcome measure	9.70 $\pm$ 1.72	Moderate
	$P = 0.700$	$P > 0.05$				
At 2 years Mean $\pm$ SD	Not followed	Not a review appointment	10.04 $\pm$ 1.98			
At 3 years Mean $\pm$ SD	Not followed	Not a review appointment	9.87 $\pm$ 2.1			
At 5 years Mean $\pm$ SD Range	Not followed	7.2 $\pm$ 1.5 (Range 3–10)	Not yet reviewed			
		$P > 0.05$				
At 8 years Mean $\pm$ SD	Not followed	Not a review appointment	Not a review appointment		9.22 $\pm$ 2.31 $P = 0.763$ bet 1–8 years	
WESAt 1-year Mean $\pm$ SD (Range)	7.76 $\pm$ 1.30 (Range 5–10)	7.8 $\pm$ 1.5 (Range 4–10)	7.6 $\pm$ 1.6 (Range 4–10)	Not an outcome measure	7.00 $\pm$ 2.37 (Range 2–10)	Moderate
	$P = 0.724$	$P > 0.05$				
At 2 years Mean $\pm$ SD	Not followed	Not a review appointment				
At 3 years Mean $\pm$ SD	Not followed	Not a review appointment				
At 5 years Mean $\pm$ SD Range	Not followed	7.9 $\pm$ 1.2 (Range 5–9)	7.7 $\pm$ 1.2 (Range 5–10)			
		$P > 0.05$				
Papilla index Percentage of complete papilla fill at 1 year	28% $P = 0.244$	43.3% The study states "No statistical difference" no data provided	33.9% 90.6%	Not given The study states "No statistical difference" no data provided	Not an outcome measure	Moderate
Percentage of complete papilla fill at 2 year	Not followed	Not a review appointment	92.8%	Not followed		
Percentage of complete papilla fill at 3 year	Not followed	Not a review appointment	88.6%	Not followed		
Percentage of complete papilla fill at 5 year	Not followed	36.5% 25.9%	Not a review appointment	Not followed		

Table 4. Risk of bias for Gjelvold et al. 2017, Hall et al. 2007 and den Hartog et al. 2016.

	Random sequence generation.	Allocation concealment	Blinding of participants and personnel	Blinding of outcome assessment	Incomplete outcome data	Selective reporting	Other sources of bias
Den Hartog et al. 2016							
Gjelvold et al. 2017							
Hall et al. 2007							

LOW RISK UNCLEAR RISK HIGH RISK

Table 5. Risk of bias for Heydeck et al. 2019 and Raes et al. 2018.

Components of EPHPP	Heydeck et al. 2019	Raes et al. 2018
Selection bias	MODERATE	MODERATE
Study design	MODERATE	MODERATE
Confounders	MODERATE	MODERATE
Blinding	WEAK	MODERATE
Data collection methods	STRONG	STRONG
Withdrawals and drop-outs	WEAK	MODERATE
Global rating for this paper	WEAK	STRONG

CONCLUSION

Within the limitations of this systematic review, it can be concluded that immediate loading of the single implants placed in healed sites of the maxillary aesthetic zone provides comparable aesthetics to conventional loading of implants in the short term. Clinicians, however, should take caution while considering the findings of this review due to the noticeable heterogeneity in confounding factors of aesthetic outcome in the included studies.

Benefits of the findings of the paper

1. The existing evidence comparing the aesthetic outcomes of immediate and conventional loading of dental implants is from implants placed at varied time points after extractions, which can introduce variables due to different healing stages. This paper looked at implants placed in healed sites as a separate entity, comparing aesthetic outcomes between immediate and conventional loading. The findings are based on five primary research papers on implants placed in healed sites.
2. The evidence from this review suggests that immediate loading of the single implants placed in healed sites of the maxillary aesthetic zone provides comparable aesthetics to conventional loading of implants in the short term. The findings of this review would help the clinician in the evidence-based decision-making process while choosing between immediate and conventional loading for single implants placed in healed sites.
3. PES, WES and PI indices of the aesthetic outcome were evaluated, and there was no clinically significant difference between the two groups.

REFERENCES

1. Brügger, O. E. et al. Implant therapy in a surgical speciality clinic: an analysis of patients, indications, surgical procedures, risk factors, and early failures. *Int J. Oral. Maxillofac. Implants* **30**, 151–160 (2015).
2. den Hartog, L., Raghoobar, G. M., Stellingsma, K., Vissink, A. & Meijer, H. J. Immediate loading of anterior single-tooth implants placed in healed sites: five-year results of a randomised clinical trial. *Int J. Prosthodont* **29**, 584–591 (2016).
3. Eposito, M. et al. Do repeated changes of abutments have any influence on the stability of peri-implant tissues? One-year post-loading results from a multicentre randomised controlled trial. *Eur. J. Oral. Implantol.* **10**, 57–72 (2017).
4. Schropp, L., Isidor, F., Kostopoulos, L. & Wenzel, A. Patient experience of, and satisfaction with, delayed-immediate vs delayed single-tooth implant placement. *Clin. Oral. Implants Res.* **15**, 498–503 (2004).
5. De Bruyn, H., Raes, S., Ostman, P. & Cosyn, J. Immediate loading in partially and completely edentulous jaws: a review of the literature with clinical guidelines. *Periodontol. 2000* **66**, 153–187 (2014).

6. Esposito, M., Grusovin, M. G., Maghaireh, H. & Worthington, H. V. Interventions for replacing missing teeth: different times for loading dental implants. *Cochrane Database Syst. Rev.* **3**, CD003878 (2013).
7. Gallucci, G. O., Hamilton, A., Zhou, W., Buser, D. & Chen, S. Implant placement and loading protocols in partially edentulous patients: a systematic review. *Clin. Oral. Implants Res.* **29**, 106–134 (2018).
8. Duyck, J. & Vandamme, K. The effect of loading on peri-implant bone: a critical review of the literature. *J. Oral. Rehabil.* **41**, 783–794 (2014).
9. Gallucci, G. O. et al. Consensus statements and clinical recommendations for implant loading protocols. *Int. J. Oral. Maxillofac. Implants* **29**, 287–290 (2014).
10. Huynh-Ba, G., Oates, T. W. & Williams, M. A. H. Immediate loading vs early/conventional loading of immediately placed implants in partially edentulous patients from the patients' perspective: a systematic review. *Clin. Oral. Implants Res.* **29**, 255–269 (2018).
11. Hof, M. et al. Patients' perspectives on dental implant and bone graft surgery: questionnaire-based interview survey. *Clin. Oral. Implants Res.* **25**, 42–45 (2014).
12. Cheng, et al. Outcomes following immediate loading of single-tooth implants in the Esthetic Zone: a systematic review and meta-analysis. *Int. J. Oral. Maxillofac. Implants* **35**(Jan), 167–177 (2020).
13. Engelhardt, S. et al. Annual failure rates and marginal bone-level changes of immediate compared to conventional loading of dental implants. A systematic review of the literature and meta-analysis. *Clin. Oral. Implants Res.* **26**, 671–687 (2015).
14. Buser, D., Chappuis, V., Belser, U. C. & Chen, S. Implant placement post-extraction in esthetic single tooth sites: when immediate, when early, when late? *Periodontol.* **2000** **73**, 84–102 (2017).
15. Benic, G. I., Mir-Mari, J. & Hämmerle, C. H. F. Loading protocols for single-implant crowns: a systematic review and meta-analysis. *Int. J. Oral. Maxillofac. Implants* **29**, 222–238 (2014).
16. Yan, Q., Xiao, L. Q., Su, M. Y., Mei, Y. & Shi, B. Soft and hard tissue changes following immediate placement or immediate restoration of single-tooth implants in the Esthetic Zone: a systematic review and meta-analysis. *Int. J. Oral. Maxillofac. Implants* **31**, 1327–1340 (2016).
17. Führauer, R. et al. Evaluation of soft tissue around single-tooth implant crowns: the pink esthetic score. *Clin. Oral. Implants Res.* **16**, 639–644 (2005).
18. Belser, U. C. et al. Outcome evaluation of early placed maxillary anterior single-tooth implants using objective esthetic criteria: a cross-sectional, retrospective study in 45 patients with a 2- to 4-year follow-up using pink and white esthetic scores. *J. Periodontol.* **80**, 140–151 (2009).
19. Jemt, T. Regeneration of gingival papillae after single-implant treatment. *Int. J. Periodontics Restor. Dent.* **17**, 326–333 (1997).
20. Lin, G., Chan, H. & Wang, H. The significance of keratinised mucosa on implant health: a systematic review. *J. Periodontol.* **84**, 1755–1767 (2013).
21. Liberati, A. et al. The PRISMA statement for reporting systematic reviews and meta-analyses of studies that evaluate health care interventions: explanation and elaboration. *PLoS Med.* **6**, 1–28 (2009).
22. Armijo-Olivo S., Stiles C. R., Hagen N. A., Biondo P. D., Cummings G. G. Assessment of study quality for systematic reviews: a comparison of the Cochrane Collaboration Risk of Bias Tool and the Effective Public Health Practice Project Quality Assessment Tool: methodological research (Wiley-Blackwell, England, 2012).
23. Cooper, L. F. et al. Comparison of radiographic and clinical outcomes following immediate provisionalization of single-tooth dental implants placed in healed alveolar ridges and extraction sockets. *Int. J. Oral. Maxillofac. Implants* **25**, 1222–1232 (2010).
24. Degidi, M., Nardi, D. & Piattelli, A. Immediate versus one-stage restoration of small-diameter implants for a single missing maxillary lateral incisor: a 3-year randomised clinical trial. *J. Periodontol.* **80**, 1393–1398 (2009).
25. Donos, N., Horvath, A., Calciolari, E. & Mardas, N. Immediate provisionalization of bone level implants with a hydrophilic surface. A five-year follow-up of a randomised controlled clinical trial. *Clin. Oral. Implants Res.* **30**, 139–149 (2019).
26. Esposito, M. et al. Immediate loading of post-extractive versus delayed placed single implants in the anterior maxilla: outcome of a pragmatic multicenter randomised controlled trial 1-year after loading. *Eur. J. oral. Implantol.* **8**, 347–358 (2015).
27. Heinemann, F. et al. Immediate occluding definitive partial fixed prosthesis versus non-occluding provisional restorations - 4-month post-loading results from a pragmatic multicenter randomised controlled trial. *Eur. J. Oral. Implantol.* **9**, 47–56 (2016).
28. Yildiz, P., Zortuk, M., Kilic, E., Dincel, M. & Albayrak, H. Esthetic outcomes after immediate and late implant loading for a single missing tooth in the anterior maxilla. *Niger. J. Clin. Pract.* **21**, 1164–1170 (2018).
29. Kolinski, M. et al. Immediate provisionalization in the esthetic zone: 1-year interim results from a prospective single-cohort multicenter study evaluating 3.0-mm-diameter tapered implants. *Clin. Oral. Investig.* **22**, 2299–2308 (2018).
30. Payer, M. et al. Immediate provisional restoration of single-piece zirconia implants: a prospective case series - results after 24 months of clinical function. *Clin. Oral. Implants Res.* **24**, 569–575 (2013).
31. Donati, M. et al. Immediate functional loading of implants in single tooth replacement: a prospective clinical multicenter study. *Clin. Oral. Implants Res.* **19**, 740–748 (2008).
32. Siebers, D., Gehrke, P. & Schliephake, H. Immediate versus delayed function of dental implants: a 1- to 7-year follow-up study of 222 implants. *Int. J. Oral. Maxillofac. Implants* **25**, 1195–1202 (2010).
33. Rieder, D. et al. Impact of placement and restoration timing on single-implant esthetic outcome - a randomised clinical trial. *Clin. Oral. Implants Res.* **27**, e80–e86 (2016).
34. Fu, P. S. et al. Optimising anterior esthetics of a single-tooth implant through socket augmentation and immediate provisionalization: a case report with 7-year follow-up. *Kaohsiung J. Med. Sci.* **28**, 559–563 (2012).
35. Gjølvd, B., Kisch, J., Chrcanovic, B. R., Albrektsson, T. & Wennerberg, A. Clinical and radiographic outcome following immediate loading and delayed loading of single-tooth implants: randomised clinical trial. *Clin. Implant Dent. Relat. Res.* **19**, 549–558 (2017).
36. Hall, J. A. G. et al. Immediately restored, single-tapered implants in the anterior maxilla: prosthodontic and aesthetic outcomes after 1 year. *Clin. Implant Dent. Relat. Res.* **9**, 34–45 (2007).
37. Heydecke, G. et al. A prospective multicenter evaluation of immediately functionalised tapered conical connection implants for single restorations in maxillary anterior and premolar sites: 3-year results. *Clin. Oral. Investig.* **23**, 1877–1885 (2019).
38. Raes, S. et al. A long-term prospective cohort study on immediately restored single tooth implants inserted in extraction sockets and healed ridges: CBCT analyses, soft tissue alterations, aesthetic ratings, and patient-reported outcomes. *Clin. Implant Dent. Relat. Res.* **20**, 522–530 (2018).
39. Chappuis, V. et al. Ridge alterations post-extraction in the esthetic zone: a 3D analysis with CBCT. *J. Dent. Res.* **92**, 1955–2015 (2013).
40. Araújo, M. G., da Silva, J., Carlos, Costa, de Mendonça, A. F. & Lindhe, J. Ridge alterations following grafting of fresh extraction sockets in man. A randomised clinical trial. *Clin. Oral. Implants Res.* **26**, 407–412 (2015).
41. Buser, D., Sennerby, L., De & Bruyn, H. Modern implant dentistry based on osseointegration: 50 years of progress, current trends and open questions. *Periodontol.* **2000** **73**, 7–21 (2017).
42. Monje, A. et al. The critical peri-implant buccal bone wall thickness revisited: an experimental study in the beagle dog. *Int. J. Oral. Maxillofac. Implants* **34**, 1328–1336 (2019).
43. Esposito, M., Maghaireh, H., Gabriella Grusovin, M., Ziounas, I. & Worthington, H. V. Soft tissue management for dental implants: what are the most effective techniques? A Cochrane systematic review. *Eur. J. Oral. Implantol.* **5**, 221–238 (2012).
44. Furze, D. et al. Influence of the fixed implant-supported provisional phase on the esthetic final outcome of implant-supported crowns: 3-year results of a randomised controlled clinical trial. *Clin. Implant Dent. Relat. Res.* **21**, 649–655 (2019).
45. Wittneben, J., Buser, D., Belser, U. C. & Brägger, U. Peri-implant soft tissue conditioning with provisional restorations in the esthetic zone: the dynamic compression technique. *Int. J. Periodontics Restor. Dent.* **33**, 447–455 (2013).
46. Martin, W. C., Pollini, A. & Morton, D. The influence of restorative procedures on esthetic outcomes in implant dentistry: a systematic review. *Int. J. Oral. Maxillofac. Implants* **29**, 142–154 (2014).

ACKNOWLEDGEMENTS

I would like to take this opportunity to thank all the team members of the VSS academy Ltd. for supporting the research project.

AUTHOR CONTRIBUTIONS

R.J.B. contributed to the conception and design of the review, data acquisition, analysis and interpretation of data collected and drafting of the article and critical revision. N.C. contributed to the acquisition of data, analysis and interpretation of data collected and drafting the article and critical revision. F.N.B. contributed to conception, design and critical revision. S.L. contributed to acquisition of data, analysis and interpretation of data collected and drafting the article and critical revision. All authors gave their final approval and agreed to be accountable for all aspects of the work.

COMPETING INTERESTS

The authors declare no competing interests.

ADDITIONAL INFORMATION

Supplementary information The online version contains supplementary material available at <https://doi.org/10.1038/s41405-021-00083-4>.

Correspondence and requests for materials should be addressed to F.B.

Reprints and permission information is available at <http://www.nature.com/reprints>

Publisher's note Springer Nature remains neutral with regard to jurisdictional claims in published maps and institutional affiliations.



Open Access This article is licensed under a Creative Commons Attribution 4.0 International License, which permits use, sharing, adaptation, distribution and reproduction in any medium or format, as long as you give appropriate credit to the original author(s) and the source, provide a link to the Creative Commons license, and indicate if changes were made. The images or other third party material in this article are included in the article's Creative Commons license, unless indicated otherwise in a credit line to the material. If material is not included in the article's Creative Commons license and your intended use is not permitted by statutory regulation or exceeds the permitted use, you will need to obtain permission directly from the copyright holder. To view a copy of this license, visit <http://creativecommons.org/licenses/by/4.0/>.

© The Author(s) 2021

