

See discussions, stats, and author profiles for this publication at: <https://www.researchgate.net/publication/386380892>

# Pathogenesis and Update on the Management of Melasma

Article in *Dermatology and Dermatitis* · November 2024

DOI: 10.31579/2578-8949/175

---

CITATIONS

0

---

READS

13

4 authors, including:



Zinah Sharara  
West Midland

14 PUBLICATIONS 21 CITATIONS

SEE PROFILE



Faris Kubba

129 PUBLICATIONS 145 CITATIONS

SEE PROFILE

# Pathogenesis and Update on the Management of Melasma

Mohammed S Al Abadie <sup>1\*</sup>, Zinah Sharara <sup>2</sup>, Kinari X Patel <sup>3</sup>, Faris Kubba <sup>4</sup>

<sup>1</sup> Medical School, University of Central Lancashire (UCLAN) and Department of Dermatology, North Cumbria Integrated Care NHS Foundation Trust.

<sup>2</sup> Community Dermatology, National Health Service, (Health Harmonie) and The Midlands Medical Academy, United Kingdom.

<sup>3</sup> Imperial College Healthcare NHS Trust, St Mary's Hospital, London, UK.

<sup>4</sup> Department of Pathology, Ealing Hospital, London North West University Healthcare NHS Trust.

**\*Corresponding Author:** Mohammed Al Abadie PhD, FRCP, Clinical Director and Consultant Dermatologist, Department of Dermatology, North Cumbria Integrated NHS Care Foundation, United Kingdom.

**Received date:** October 08, 2024; **Accepted date:** November 14, 2024; **Published date:** November 22, 2024

**Citation:** Mohammed S Al Abadie, Zinah Sharara, Kinari X Patel, Faris Kubba, (2024), Pathogenesis and Update on the Management of Melasma, *Dermatology and Dermatitis*, 9(8); DOI:10.31579/2578-8949/175

**Copyright:** © 2024, Mohammed Al Abadie. This is an open-access article distributed under the terms of The Creative Commons. Attribution License, which permits unrestricted use, distribution, and reproduction in any medium, provided the original author and source are credited.

## Abstract

Melasma is a disfiguring skin disorder characterised by brown or grey-brown patches on the skin, often affecting the face. It is frequently recalcitrant to treatment. Melasma treatment options vary in mode and effectiveness, including topical creams, laser therapies, and systemic medications. Despite the array of available treatments, achieving consistent and satisfactory results remains difficult, which necessitates ongoing research to develop safer and more effective therapeutic strategies for treatment of melasma. The aim of the article is to provide a comprehensive review of the current understanding of melasma's complex pathogenesis, as well as to examine and evaluate existing and emerging treatment options to guide clinical approaches for more effective and individualized management of melasma.

**Keywords:** melasma; chloasma; topical treatment; systemic treatment; laser; tranexamic acid

## Introduction

Melasma is a condition resulting in increased pigmentation of the skin. It typically arises as bilateral darkened patches or macules on areas of the face such as the cheeks. Still, it also affects other areas such as the chin, forehead, upper lip and forearms [1]. Melasma more frequently occurs in females and usually in those aged between 20 and 40 years. Frequent occurrence noted in Fitzpatrick skin types IV-VI and the prevalence was found mainly in certain ethnicities, including Hispanic, African American and Asian women [2].

## Pathogenesis

The underlying pathophysiology of melasma is complex. Primarily, it involves increased melanin production, which is either deposited in the dermis or phagocytized by keratinocytes [3]. Over the years, numerous processes have also been identified as contributing to melasma, basement membrane disruption leads to the descent of melanocytes down into the dermis, this is driven by elevated levels of MMP-2 and MMP-9 [3]. Chronic UV exposure plays a significant role and consequently facilitates vascularization which requires anti-aging and anti-angiogenic treatment, moreover, mast cells may initiate epidermal pigmentation, which is the main feature of melasma [4].

Thus, it has been identified that there is not one specific triggering factor for melasma, but rather a number of contributing factors, including genetic predisposition, pregnancy, sun exposure, and certain medications [5].

Several phenotypic alterations have been identified in the epidermis and upper dermis in melasma, primarily related to the deficit of autophagy in melanocytes, and the senescence of fibroblasts. The role of endocrine factors and oxidative stress are matters for future investigation regarding their systemic and local microenvironment actions and how radiation of different wavelengths interferes with melanogenesis in melasma [5].

## Pathological Findings

Histopathological findings include increased melanin staining of the basal keratinocytes and increased melanophages in the upper dermis (Figures 1 and 2). Other nonspecific findings have also been described, including moderate to severe solar elastosis, basal cell vacuolar degeneration, increased vascularization, and an increased number of mast cells [6].



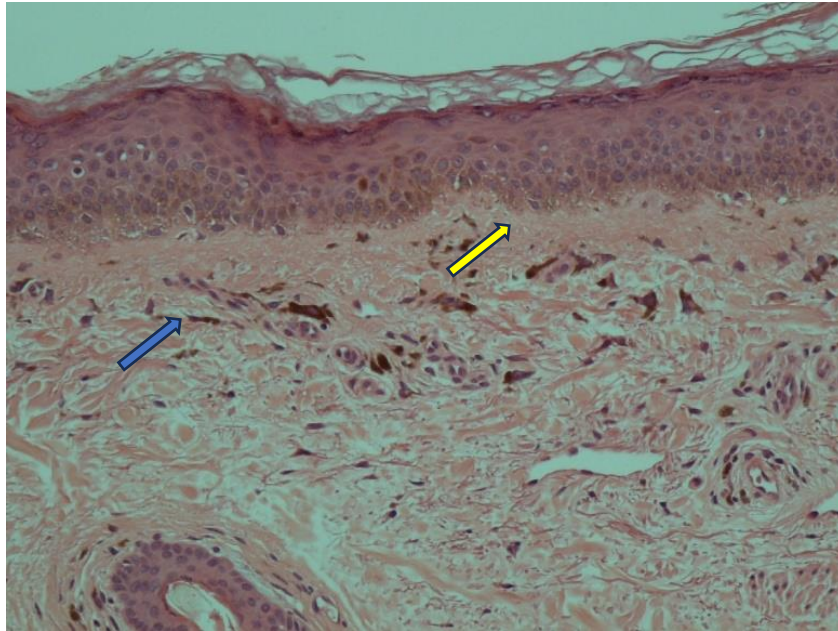

**Figure 1:** H&E stain x 200: Basal epidermal hyperpigmentation (yellow arrow) and melanophages in the upper dermis (blue arrow)



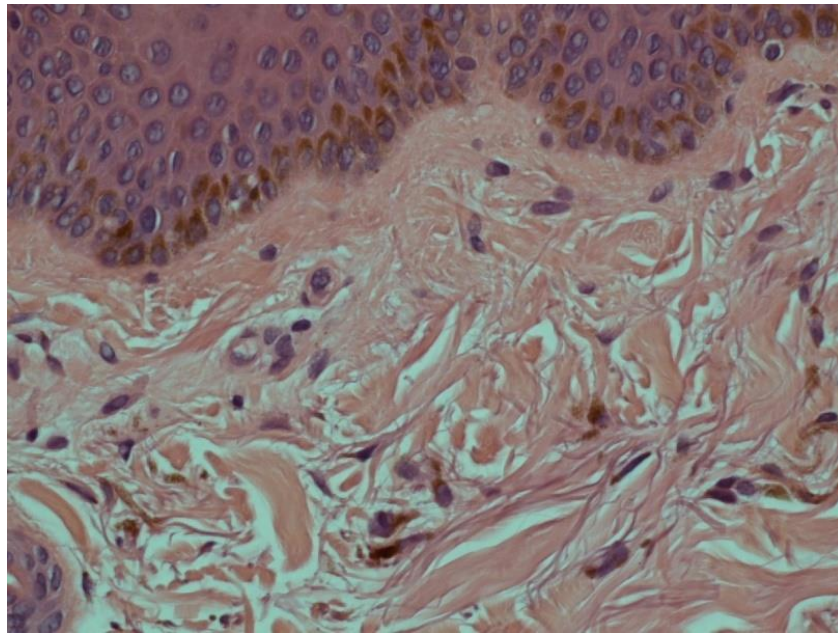

**Figure 2:** H&E x 400 higher magnification of figure 1 (Courtesy of Dr F Kubba)

### Topical therapies

Topical therapies are the first-line therapy for melasma [8]. Typically, the target is inhibiting melanin production.

Management Melasma therapy appears challenging due to its compound, multifactorial aetiology, high recurrence rate and treatment resistance. Management ranges from topical therapies to light and laser therapies. These varying approaches, target different pathways in the pathogenesis of melasma, including melanogenesis, melanocyte production and

angiogenesis. Managing melasma is particularly challenging, and often a combination approach is required. This in turn, can have quite significant psychological impacts on patients [7]. Hydroquinone is one of the most well-known agents used in melasma [9]. It usually takes effect by interacting with tyrosinase to reduce the melanin produced. Hydroquinone, in varying strengths, has been used in managing melasma for a long time (most commonly 2% to 5% cream formulations).



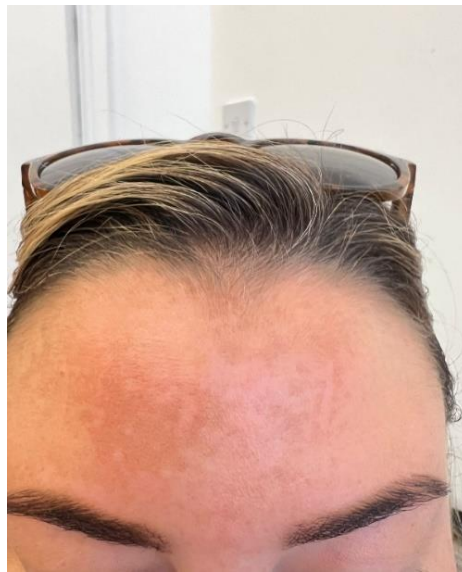

**Figure 3:** ill-defined hyper-pigmented patches on the forehead

However, its safety and side effects remain a concern due to its unstable form. Side effects include ochronosis and irritant dermatitis. The latter has frequently been identified as a dose dependent side effect. Given its varying efficacy and side effects, hydroquinone is often used in combination with other treatments including steroids, retinoids and peels.

A triple combination cream (TCC) also known; Kligman's formula, is a combination therapy involving 4% HQ, 0.05% tretinoin, and 0.01% fluocinolone acetonide [10]. TCC is the only HQ-containing drug approved by the United States Food and Drug Administration (FDA) for the treatment of melasma and is highly effective with improvement or clearance in a large **proportion** of patients. The components of Kligman's formula can be combined or individually [11, 12].

Topical steroids inhibit endothelin-1 production and granulocyte macrophage colony-stimulating factor, both are crucial for UV-induced melanogenesis [13,14] this contributes to treatment of melasma as an anti-inflammatory way as well as suppression of melanin production. They have been identified as more effective, when used in combination with other topical agents. It is prudent that the effects of long-term steroid use are highlighted to avoid further dermatological issues such as skin atrophy, striae and telangiectasia [15]. Common steroids that are used in managing melasma include dexamethasone, hydrocortisone, and mometasone furoate.

Retinoids are another standard mode of topical therapy. The most common in this group is tretinoin which demonstrates an anti-ageing effect and depigmenting properties<sup>16</sup>. Retinoids were identified to be useful, when used in conjunction with hydroquinone and steroid [17]. However, following its repeated use, it was found to be as effective as an individual therapy [18]. This agent has impacts at various stages of melanin production including reducing tyrosinase activity and epidermopoiesis. Side effects with retinoids use include dryness, scaling and erythema.

Acids such as kojic acid, azelaic acid and tranexamic acid are further topical treatments that have also been widely used [4]. These are recommended before chemical peels and laser therapy.

Camouflage creams, although they do not impact melasma's pathogenesis, they are found to be significant in improving patient welfare and self-esteem [19]. They are well recognised and frequently used to manage the psychological impacts of conditions like melasma.

#### Oral therapies

Auctores Publishing LLC – Volume 9(8)-175 www.auctoresonline.org  
ISSN: 2578-8949

Recently, systemic treatment has emerged as a potential armamentarium in melasma, among which are antioxidants that have been described to show effects in the treatment for melasma [20]. However, no standard oral regimen has been launched so far. Vitamin E is mainly combined with vitamin C. Vitamin E stabilizes cell membranes and decreases UV-induced oxidative damage. Polypodium Leucotomos extract is a natural extract with photoprotective and antioxidant properties. It can help in preventing UV-induced skin damage. Glutathione acts as a robust antioxidant endogenous to cells that can reduce melanin production, and can be administered orally or intravenously for skin lightening [17].

Tranexamic acid is an oral agent that inhibits plasmin and significantly decreases the lesional melanin index and the erythema index. Histological examination showed marked reduction in the level of epidermal pigmentation and the number of mast cells and vessels [3].

Oral tranexamic acid was found effective in treating melasma, either as stand-alone or adjunct therapy [21].

#### Chemical skin peels

Chemical peels are treatment option for melasma and are typically considered a secondary approach in the management plan.

The mechanism of action involves increasing the speed of desquamation and encouraging epidermal "remodelling", which results in the removal of epidermal melanin and suspending the transfer of melanosomes [22].

Important active ingredients in peels include alpha and beta hydroxy acids, which act on reducing tyrosinase activity. These should be used with caution given the risk of exacerbation or relapse in patients with melasma.

Chemical peels like glycolic acid demonstrate promising effects when combined topical products [23].

Other agents, including SA, TCA, and lactic acid, have been explored for chemical peeling in patients with melasma [20].

Lactic acid was found to be an effective and safe peeling agent in the treatment of melasma, and it was as effective as Jessner's solution [24].

#### Light and laser therapy

Laser uses energy to identify and ablate chromophores such as melanin. Although it is an identified therapy for melasma, it is far from being a first-line treatment given the poor aesthetic outcome [7]. A frequent side

effect is post-inflammatory pigment alteration. Another form of light therapy is intense pulse light, otherwise known as IPL. IPL has been proven effective in several small-scale studies as an individual and combined therapy [25, 26, 27].

In regards to energy-based device monotherapy, ablative lasers like CO2 laser and Er:YAG laser are used in the treatment of melasma. The mechanism of action is not entirely understood. Still, a consequence of tissue vaporization, CO2 laser can indirectly reduce melanin deposits from both the epidermis and dermis and decrease the epidermal melanocytes and melanin content, during the healing process. The outcome is epidermal regeneration which can ameliorate hyperpigmentation [28]. The risk of postprocedural dyspigmentation is an imminent problem.

The efficacy of combined approach including lasers was more effective than monotherapy.

PDL improves mMASI scores and a significant decline in the expression of VEGF levels [29]. Moreover, both pixel Q-switched Nd:YAG (PQSN DY), and Pixel Er:YAG, showed positive results as monotherapy in melasma[24]. Picosecond and nanosecond Nd:YAG 1064nm were compared in a split face randomised trial, although efficacy was found to be the same, picosecond was less painful and carried less chance of melasma exacerbation [30].

The concept of laser toning is currently adapted in the treatment of melasma [31]. This entitles employing a 1064nm Nd: YAG laser with a low-fluence, multi-pass technique. By affecting melanocytes and late-stage melanosomes, this laser therapy improves the outcome with fewer adverse effects. However, punctate leukoderma is a developing concern [19].

In the same context, radiofrequency (RF) devices, employing alternative energy sources, showed promising outcomes especially RF with microneedling enhancing as it helps with melanin elimination [32].

### Sun protection

Alongside the above medical agents used in managing melasma, several broader measures are advised to promote skin protection. These include encouraging patients to minimise heat and light exposure, use high-protection factor sun lotion all year round (this should involve protection from UVA, UVB, and visible light), and wear broad-brimmed hats while outside and exposed to the sun. Although cosmetically not appealing, it is evident that sunscreen with either iron oxide or large-size (>200 nm) titanium dioxide and zinc oxide is advised [33].

### Conclusion

In this review, we have listed the available therapies for melasma, which is often refractory to treatment and has a high chance of recurrence. Thus, a combined and safe treatment algorithm aiming for epidermal depigmentation and improving dermal photoaging is crucial to prevent recurrence. Melasma management can be effectively pursued through a stepwise strategy. This approach begins with implementing sun protection and topical treatments and gradually progresses to more advanced interventions. Such a method aims to minimize potential side effects while optimizing the efficacy of the therapy.

Individuals with different skin tones require distinct treatment approaches. It is essential to consider the potential side effects and complications of the planned treatments, as well as the specific characteristics of their melasma.

### References:

1. Neagu N, Conforti C, Agozzino M, Marangi GF, Morariu SH, Pellacani G et al. (2022). Melasma treatment: a systematic review. *J Dermatolog Treat* 33:1816-1837

2. Taylor SC. (2003). Epidemiology of skin diseases in ethnic populations. *Dermatologic clinics*, 21(4):601-607.
3. Basit H, Godse KV, Al About AM. Melasma. [Updated 2023 Aug 8]. *StatPearls*. 2024.
4. Ana Cláudia C. Espósito, Daniel P. Cassiano, Carolina N. da Silva, Paula B. Lima, Joana A. F. Dias, Karime Hassun, Ediléia Bagatin, Luciane D. B. Miot, and Hélio Amante Mio. (2022). Update on Melasma—Part I: Pathogenesis. *Dermatol Ther (Heidelb)*, 12(9):1967-1988.
5. Espósito AC, Cassiano DP, da Silva CN, Lima PB, Dias JA, Hassun K, Bagatin E, Miot LD, Miot HA. (2022). Update on melasma—Part I: pathogenesis. *Dermatology and Therapy*, 12(9):1967-1988.
6. Kwon SH, Hwang YJ, Lee SK, Park KC. (2016). Heterogeneous pathology of melasma and its clinical implications. *International journal of molecular sciences*, 17(6):824.
7. Grimes P. (2003). Incidence and psychosocial implications of melasma. InPoster presented at the American Academy of Dermatology, Summer Meeting, New York, New York, 25.
8. Ogbecchie-Godec OA, Elbuluk N. (2017). Melasma: an up-to-date comprehensive review. *Dermatology and therapy*, 7:305-318.
9. Arefiev KL, Hantash BM. (2012). Advances in the treatment of melasma: a review of the recent literature. *Dermatologic surgery*, 1;38:971-984.
10. Bologna JL, Sodi SA, Osber MP, Pawelek JM. (1995). Enhancement of the depigmenting effect of hydroquinone by cystamine and buthionine sulfoximine. *British Journal of Dermatology*, 133(3):349-357.
11. Taylor SC, Torok H, Jones T, Lowe N, Rich P, Tschen E, Menter A, Baumann L, Wieder JJ, Jarratt MM, Pariser D. (2003). Efficacy and safety of a new triple-combination agent for the treatment of facial melasma. *CUTIS-NEW YORK*, 1;72(1):67-73.
12. Mohammed Al Abadie., et al. (2021). The Efficacy and Safety of Oral Tranexamic Acid (TXA) in the Treatment of Melasma". *Acta Scientific Women's Health* 3.10:57-59.
13. Jo JY, Chae SJ, Ryu HJ. (2024). Update on Melasma Treatments. *Annals of Dermatology*, 36(3):125.
14. Sarkar R, Kaur C, Bhalla M, Kanwar AJ. (2002). The combination of glycolic acid peels with a topical regimen in the treatment of melasma in dark-skinned patients: a comparative study. *Dermatologic surgery*, 1;28(9):828-832.
15. Sharquie KE, Al-Tikreety MM, Al-Mashhadani SA. (2006). Lactic acid chemical peels as a new therapeutic modality in melasma in comparison to Jessner's solution chemical peels. *Dermatologic surgery*, 1;32(12):1429-1436.
16. Shah SD, Aurangabadkar SJ. (2019). Laser toning in melasma. *Journal of cutaneous and aesthetic surgery*. 1:12(2):76-84.
17. Mahajan VK, Patil A, Blicharz L, Kassir M, Konnikov N, Gold MH, Goldman MP, Galadari H, Goldust M. (2022). Medical therapies for melasma. *Journal of cosmetic dermatology*, 21(9):3707-3728.
18. Griffiths CE, Finkel LJ, Ditre CM, Hamilton TA, Ellis CN, Voorhees JJ. (1993). Topical tretinoin (retinoic acid) improves melasma. A vehicle-controlled, clinical trial. *British Journal of Dermatology*. 1:129(4):415-21.
19. Levy LL, Emer JJ. (2012). Emotional benefit of cosmetic camouflage in the treatment of facial skin conditions: personal experience and review. *Clinical, Cosmetic and Investigational Dermatology*. 1:173-182.
20. Saliou, C., Kitazawa, M., McLaughlin, L., Yang, J.P., Lodge, J.K., Tetsuka, T., Iwasaki, K., Cillard, J., Okamoto, T. and Packer, L., (1999). Antioxidants modulate acute solar ultraviolet radiation-induced NF-kappa-B activation in a human

- keratinocyte cell line. *Free Radical Biology and Medicine*, 26(1-2):174-183
21. Mohammed Al Abadie., et al. The Efficacy and Safety of Oral Tranexamic Acid (TXA) in the Treatment of Melasma. *Acta Scientific Women's Health* 3.10 (2021): 57-59.
  22. Jo JY, Chae SJ, Ryu HJ. (2024). Update on Melasma Treatments. *Annals of Dermatology*. 36(3):125.
  23. Sarkar R, Kaur C, Bhalla M, Kanwar AJ. (2002). The combination of glycolic acid peels with a topical regimen in the treatment of melasma in dark-skinned patients: a comparative study. *Dermatologic surgery*, 1:28(9):828-832.
  24. Sharquie KE, Al-Tikreety MM, Al-Mashhadani SA. (2006). Lactic acid chemical peels as a new therapeutic modality in melasma in comparison to Jessner's solution chemical peels. *Dermatologic surgery*, 32(12):1429-1436.
  25. Wang CC, Hui CY, Sue YM, Wong WR, Hong HS. (2004). Intense pulsed light for the treatment of refractory melasma in Asian persons. *Dermatologic surgery*, 30(9):1196-1200.
  26. Tong LG, Wu Y, Wang B, Xu XG, Tu HD, Chen HD, Li YH. (2017). Combination of fractional QSRL and IPL for melasma treatment in Chinese population. *Journal of Cosmetic and laser therapy*, 19(1):13-17.
  27. Garg, S., Vashisht, K.R. and Makadia, S., (2019). A prospective randomized comparative study on 60 Indian patients of melasma, comparing pixel Q-switched NdYAG (1064 nm), super skin rejuvenation (540 nm) and ablative pixel erbium YAG (2940 nm) lasers, with a review of the literature. *Journal of Cosmetic and Laser Therapy*, 21(5):297-307.
  28. Morais OO, Lemos ÉF, Sousa MC, Gomes CM, Costa IM, Paula CD. (2013). The use of ablative lasers in the treatment of facial melasma. *Anais Brasileiros de Dermatologia*, 88:238-242.
  29. Hassan AM, Elfar NN, Rizk OM, Eissa NY. (2018). Pulsed dye laser versus intense pulsed light in melasma: a split-face comparative study. *Journal of Dermatological Treatment*, 29(7):725-732.
  30. Yao H, Shen S, Gao X, Feng J, Song X, Xiang W. (2024). Definition of refractory melasma and its treatment: a review. *Lasers in Medical Science*, 39(1):118.
  31. Shah SD, Aurangabadkar SJ. (2019). Laser toning in melasma. *Journal of cutaneous and aesthetic surgery*, 12(2):76-84.
  32. Jung JW, Kim WO, Jung HR, Kim SA, Ryoo YW. (2019). A face-split study to evaluate the effects of microneedle radiofrequency with Q-switched Nd: YAG laser for the treatment of melasma. *Annals of Dermatology*, 31(2):133-138.
  33. Verallo-Rowell VM, Pua JM, Bautista D. (2008). Visible light photopatch testing of common photocontactants in female filipino adults with and without melasma: a cross-sectional study. *J Drugs Dermatol*, 7(2):149-156.



This work is licensed under Creative Commons Attribution 4.0 License

To Submit Your Article Click Here:

**Submit Manuscript**

DOI:10.31579/2578-8949/175

#### Ready to submit your research? Choose Auctores and benefit from:

- fast, convenient online submission
- rigorous peer review by experienced research in your field
- rapid publication on acceptance
- authors retain copyrights
- unique DOI for all articles
- immediate, unrestricted online access

At Auctores, research is always in progress.

Learn more <https://auctoresonline.org/journals/dermatology-and-dermatitis>